

## A Systematic Histopathology Protocol Led to Discovery of the High Prevalence of Eosinophilic Gastritis and/or Eosinophilic **Duodenitis in Patients with Moderate–Severe Gastrointestinal Symptoms: Results from 2 Prospective Studies**

<sup>5</sup>Department of Clinical Development, Allakos Inc. Redwood City, CA; <sup>6</sup>Faculty of Health and Medicine, University of Newcastle, New South Wales, Australia

Robert M. Genta MD<sup>1</sup>, Kevin O. Turner DO<sup>2</sup>, Margaret H. Collins MD<sup>3</sup>, Marjorie M. Walker BMBS<sup>4</sup>, Amol P. Kamboj MD<sup>5</sup>, Henrik S. Rasmussen MD PhD<sup>5</sup>, Nicholas J. Talley MD PhD<sup>6</sup> <sup>1</sup>Baylor College of Medicine, Houston, TX; <sup>2</sup>Department of Pathology, UT Southwestern, Dallas, TX; <sup>3</sup>Department of Cincinnati, OH; <sup>4</sup>Anatomical Pathology, University of Newcastle, New South Wales, Australia;

## BACKGROUND

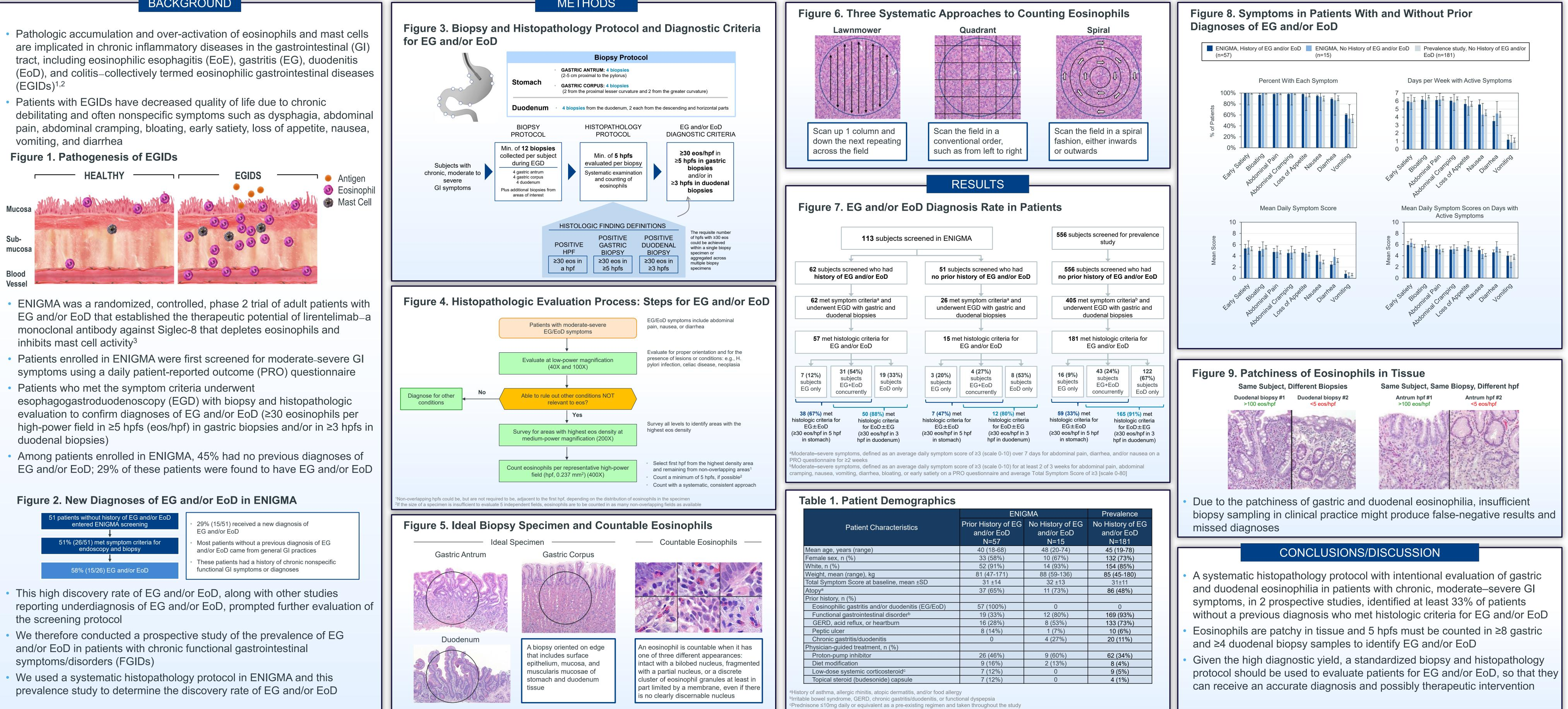

## METHODS

